

Morgagnian cataract

Category(ies): [Cataract](#), [Lens](#)

Contributor: [Jesse Vislisel, MD](#)

Photographer: [Stefani Karakas, CRA](#)

Morgagnian cataracts are advanced cortical cataracts in which the nucleus is freely mobile within liquefied cortex. In this photo, a brunescient nucleus can be seen sunken to the bottom of the capsular bag with the white, liquefied cortex visible superiorly.



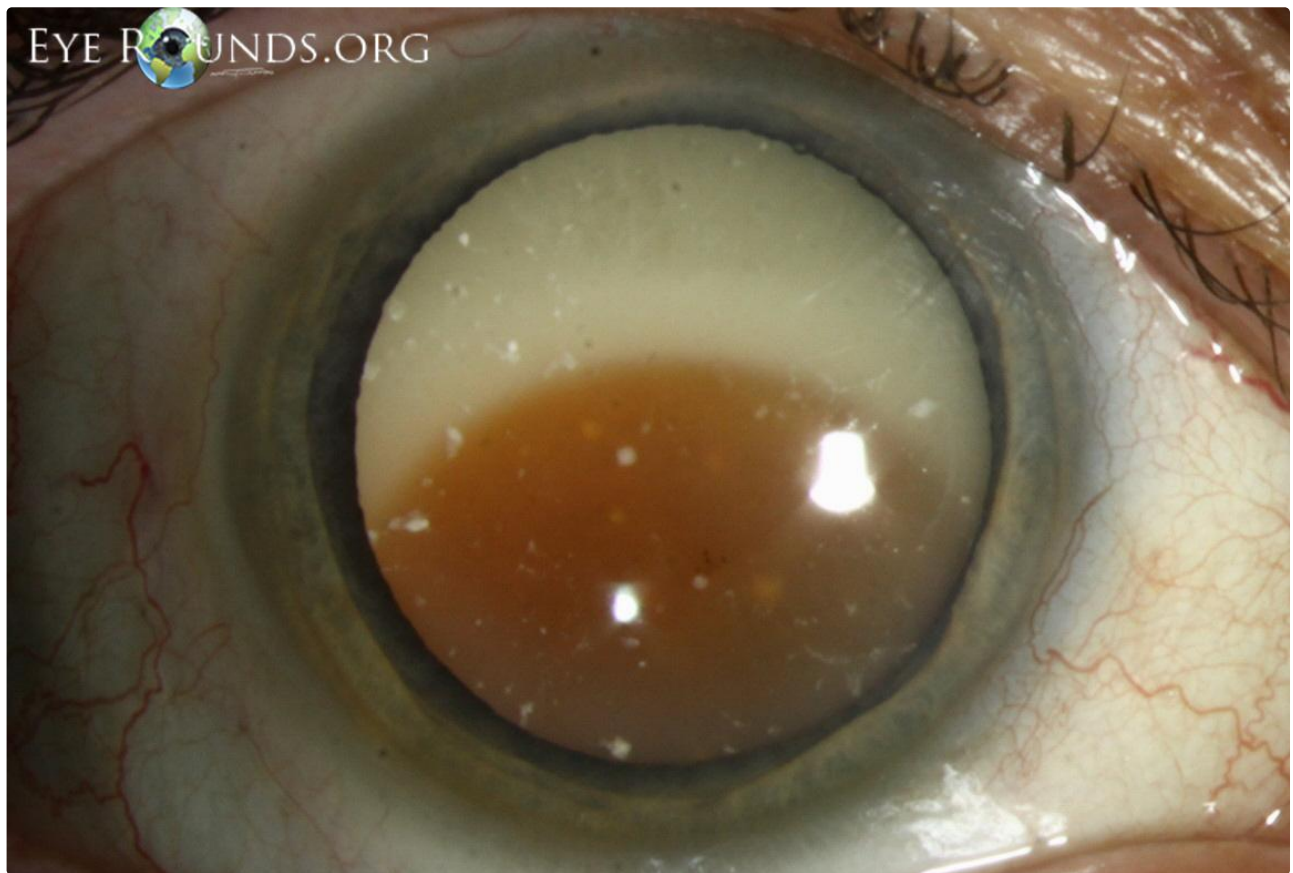

[Enlarge](#)

[Download](#)



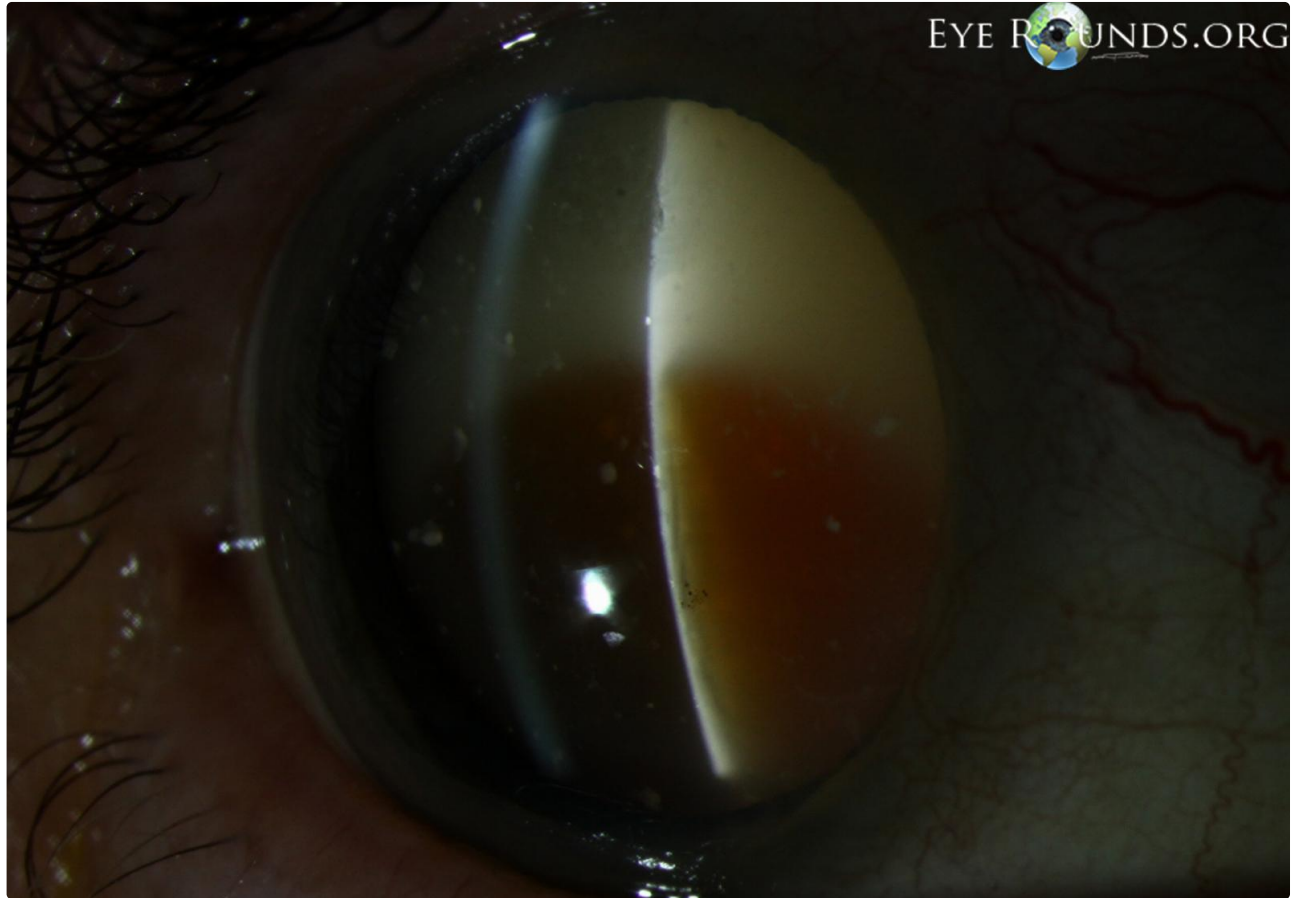

[Enlarge](#)

[Download](#)

Image Permissions:



Ophthalmic Atlas Images by [EyeRounds.org](#), [The University of Iowa](#) are licensed under a [Creative Commons Attribution-NonCommercial-NoDerivs 3.0 Unported License](#).

Address

University of Iowa
Roy J. and Lucille A. Carver College
of Medicine
Department of Ophthalmology and
Visual Sciences

Legal

Copyright © 2019 The University of
Iowa. All Rights Reserved
[Report an issue with this page](#)
[Web Privacy Policy](#) |
[Nondiscrimination Statement](#)

Related Links

[Cataract Surgery for Greenhorns](#)
[EyeTransillumination](#)
[Gonioscopy.org](#)
[Iowa Glaucoma Curriculum](#)
[Iowa Wet Lab](#)

EyeRounds Social Media

Follow



200 Hawkins Drive
Iowa City, IA 52242

[Support Us](#)

[Patient Information](#)
[Stone Rounds](#)
[The Best Hits Bookshelf](#)

[Receive notification of new cases,
sign up here](#)
[Contact Us](#)
[Submit a Suggestion](#)