## Hyphema following aborted iStent procedure

**Category(ies):** Cataract, Glaucoma

**Contributor:** [Austin R. Fox, MD](#), and Michael Griess, MD

**Photographer:** Moneeb Akhtar, BS



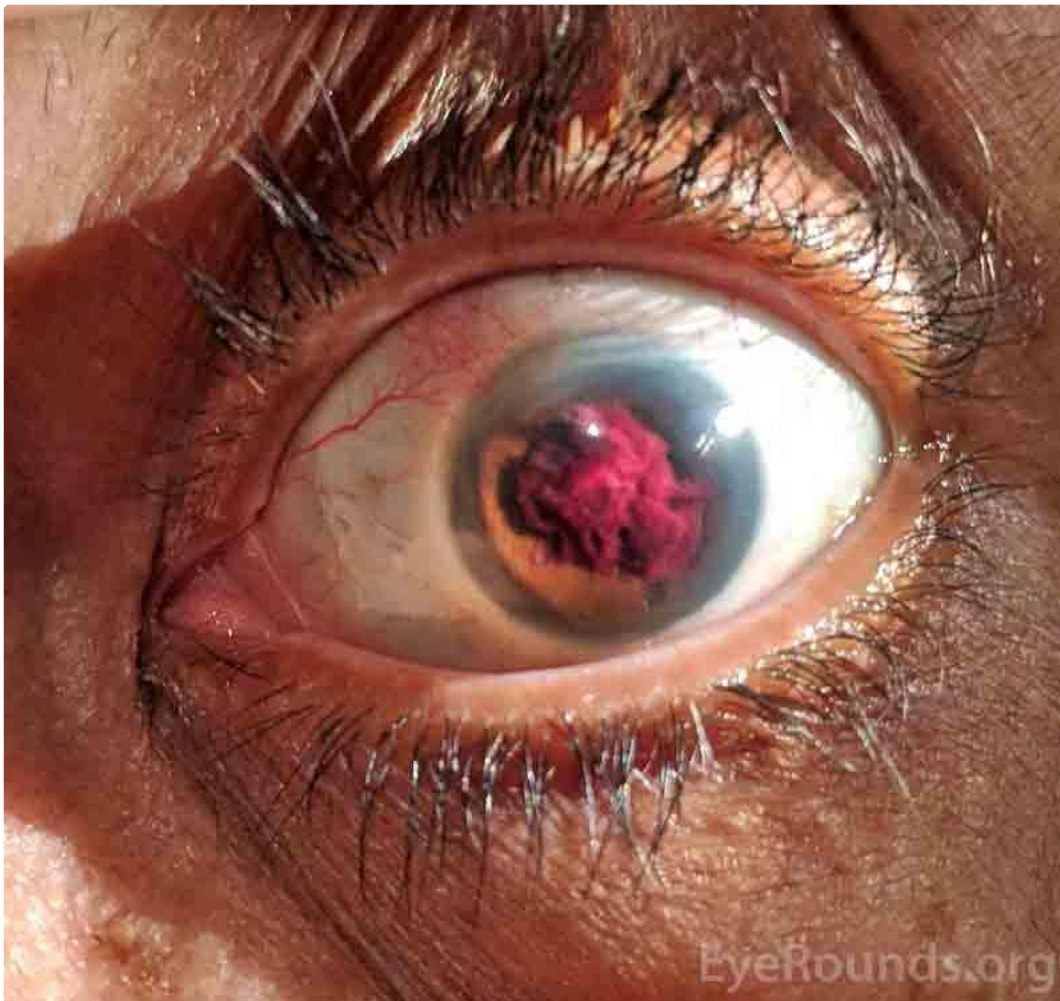

External photograph of the left eye shows a contracting post-operative hyphema two weeks after an iStent® trabecular micro-bypass procedure. The surgery had been aborted due to development of a hyphema and poor view. A hyphema is a rare complication during iStent insertion but has been reported in several publications [1-7]. However, microhyphemas observed on gonioscopy after the iStent procedure are more commonly seen.

[Enlarge](#) [Download](#)

### References:

1. Samuelson TW, Katz LJ, Wells JM, Duh YJ, Giamporcaro JE; US iStent Study Group. Randomized evaluation of the trabecular micro-bypass stent with phacoemulsification in patients with glaucoma and cataract. *Ophthalmology*. 2011;118(3):459-67.

2. Patel I, de Klerk IA, Au L. Manchester iStent study: early results from a prospective UK case series. *Clin Exp Ophthalmol*. 2013;41(7):648-52.
3. Sandhu S, Arora S, Edwards MC. A case of delayed-onset recurrent hyphema after iStent surgery. *Can J Ophthalmol*. 2016;51(6):e165-e167.
4. Buchacra O., Duch S., Milla E., and Stirbu O.: One-year analysis of the iStent trabecular microbypass in secondary glaucoma. *Clin Ophthalmol* 2011; 5: pp. 321-326
5. Donnenfeld ED, Solomon KD, Voskanyan L, Chang DF, Samuelson TW, Ahmed II, Katz LJ. A prospective 3-year follow-up trial of implantation of two trabecular microbypass stents in open-angle glaucoma. *Clin Ophthalmol*. 2015;9:2057-65.
6. Khouri AS, Megalla MM. Recurrent hyphema following iStent surgery managed by surgical removal. *Can J Ophthalmol*. 2016;51(6):e163-e165.
7. Shiba D, Hosoda S, Yaguchi S, Ozeki N, Yuki K, Tsubota K. Safety and Efficacy of Two Trabecular Micro-Bypass Stents as the Sole Procedure in Japanese Patients with Medically Uncontrolled Primary Open-Angle Glaucoma: A Pilot Case Series. *J Ophthalmol*. 2017;2017:9605461.

## Image Permissions:



Ophthalmic Atlas Images by [EyeRounds.org](http://EyeRounds.org), [The University of Iowa](http://The University of Iowa) are licensed under a [Creative Commons Attribution-NonCommercial-NoDerivs 3.0 Unported License](https://creativecommons.org/licenses/by-nc-nd/3.0/).

### Address

University of Iowa  
 Roy J. and Lucille A. Carver College  
 of Medicine  
 Department of Ophthalmology and  
 Visual Sciences  
 200 Hawkins Drive  
 Iowa City, IA 52242

[Support Us](#)

### Legal

Copyright © 2019 The University of  
 Iowa. All Rights Reserved  
[Report an issue with this page](#)  
[Web Privacy Policy](#) |  
[Nondiscrimination Statement](#)

### Related Links

[Cataract Surgery for Greenhorns](#)  
[EyeTransillumination](#)  
[Gonioscopy.org](#)  
[Iowa Glaucoma Curriculum](#)  
[Iowa Wet Lab](#)  
[Patient Information](#)  
[Stone Rounds](#)  
[The Best Hits Bookshelf](#)

### EyeRounds Social Media

Follow



Receive notification of new cases,  
[sign up here](#)  
[Contact Us](#)  
[Submit a Suggestion](#)