Anterior chamber intraocular lens (ACIOL) implant

Category(ies): Cataract, Lens

Contributor: Jesse Vislisel, MD; Thomas A. Oetting, MS, MD

This is an anterior chamber intraocular lens (ACIOL) implant that was placed in a patient with history of aphakia after congenital cataract extraction and contact lens intolerance.

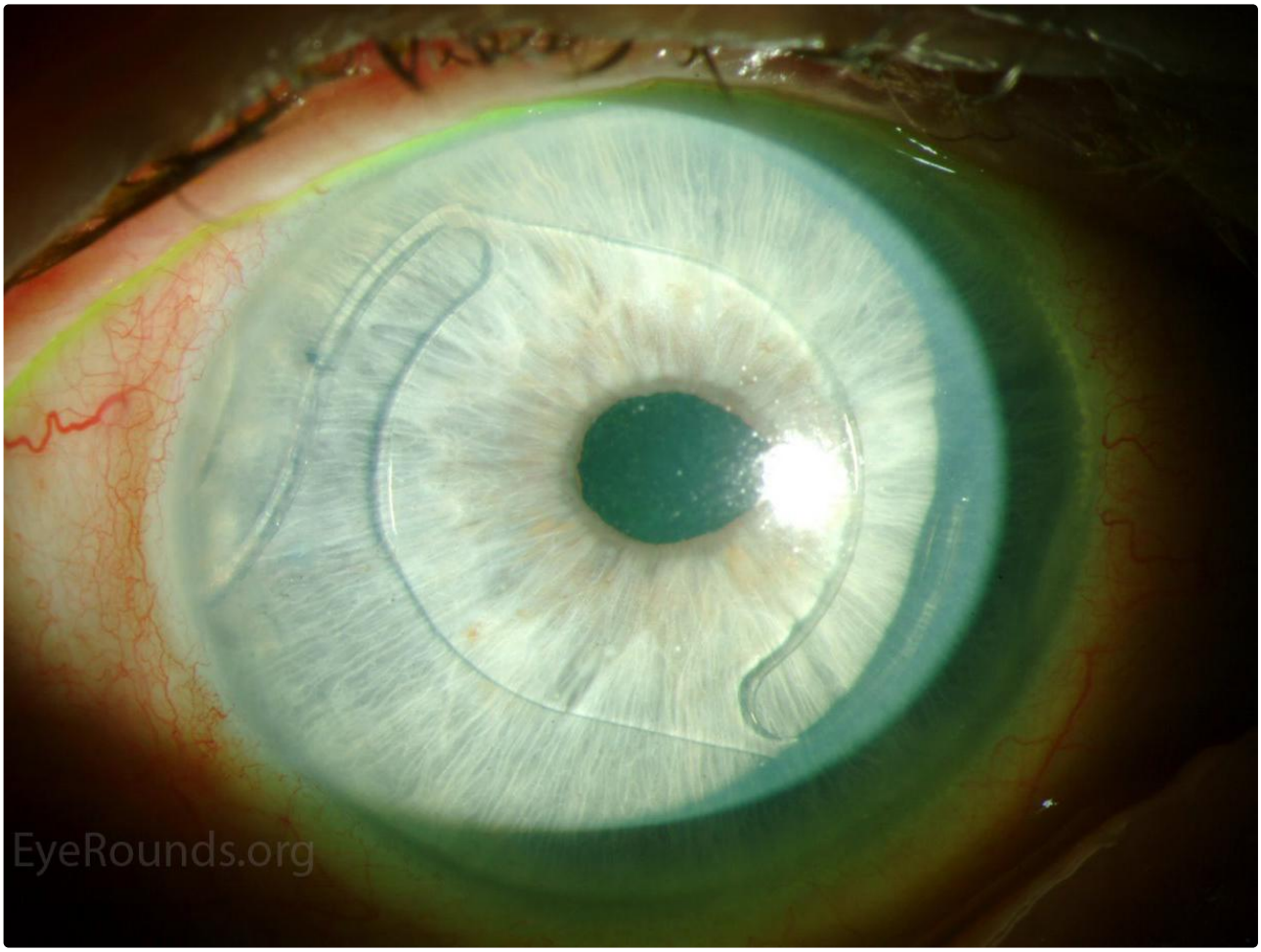

OD- anterior chamber intraocular lens (ACIOL) implant

Enlarge Download

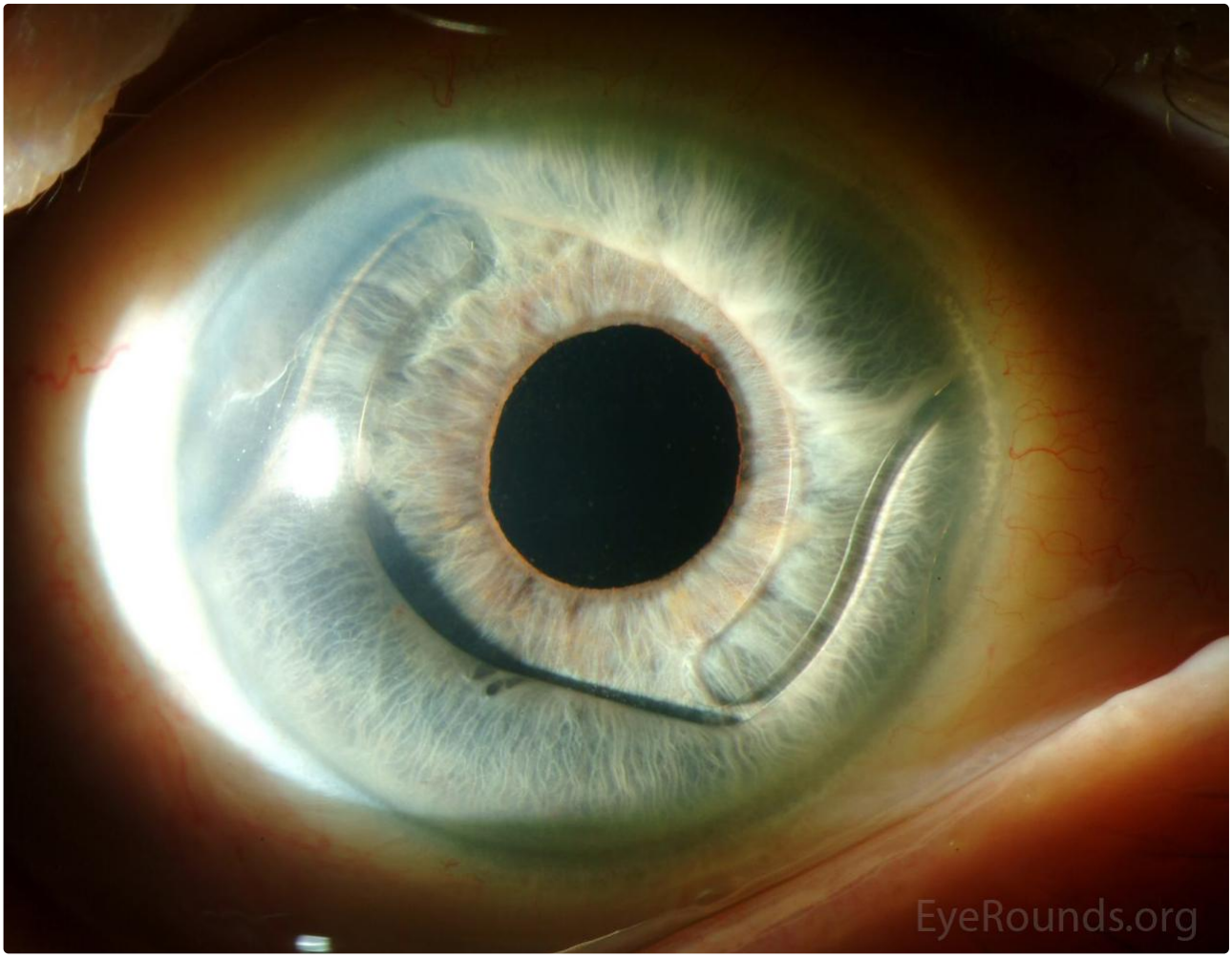

OS - anterior chamber intraocular lens (ACIOL) implant

Enlarge Download

Image Permissions:

Ophthalmic Atlas Images by EyeRounds.org, The University of Iowa are licensed under a Creative Commons Attribution-NonCommercial-NoDerivs 3.0 Unported License.

Related Articles

Address

University of Iowa
Roy J. and Lucille A. Carver College of Medicine
Department of Ophthalmology and Visual Sciences
200 Hawkins Drive
Iowa City, IA 52242

Support Us

Legal

Copyright © 2019 The University of Iowa. All Rights Reserved
Report an issue with this page
Web Privacy Policy | Nondiscrimination Statement

Related Links

Cataract Surgery for Greenhorns
EyeTransillumination
Gonioscopy.org
Iowa Glaucoma Curriculum
Iowa Wet Lab
Patient Information
Stone Rounds
The Best Hits Bookshelf

EyeRounds Social Media

Follow

Receive notification of new cases, sign up here
Contact Us
Submit a Suggestion