

# EyeRounds.org

## Thyroid eye disease

Category(ies): [Oculoplastics](#)

Contributor: [Jordan Graff, MD](#)



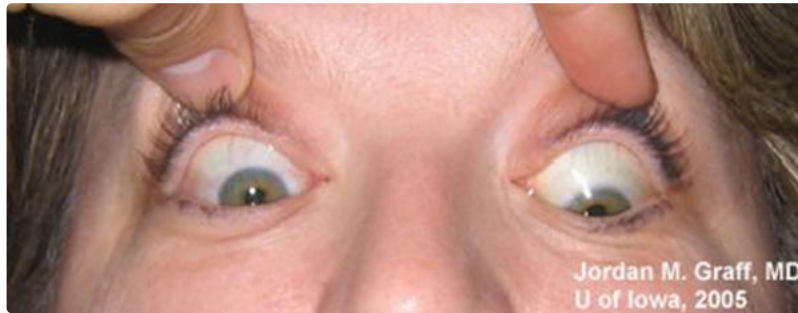

Jordan M. Graff, MD  
U of Iowa, 2005

This patient complained of double vision on down gaze. Restriction of the right eye in attempted downgaze is evident on exam.

[Enlarge](#) [Download](#)



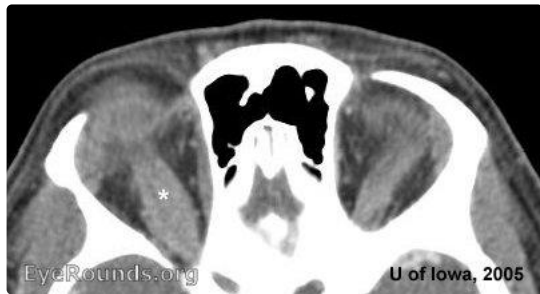

EyeRounds.org U of Iowa, 2005

Infiltration of the right superior rectus muscle is clearly seen on this CT scan (marked with \*). Compare this to the contralateral superior rectus.

[Enlarge](#) [Download](#)

### Image Permissions:



Ophthalmic Atlas Images by [EyeRounds.org, The University of Iowa](#) are licensed under a [Creative Commons Attribution-NonCommercial-NoDerivs 3.0 Unported License](#).



### Related Articles





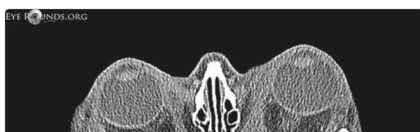

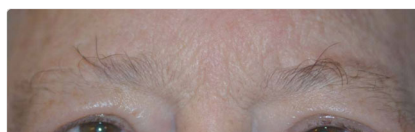

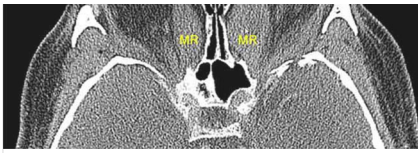

[Related Atlas Entry: Enlarged muscle bellies in thyroid eye disease](#)



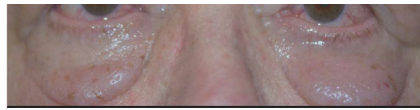

[Related Tutorial: Enlarged muscle bellies in thyroid eye disease](#)

## Address

University of Iowa  
Roy J. and Lucille A. Carver College  
of Medicine  
Department of Ophthalmology and  
Visual Sciences  
200 Hawkins Drive  
Iowa City, IA 52242

[Support Us](#)

## Legal

Copyright © 2019 The University of  
Iowa. All Rights Reserved  
[Report an issue with this page](#)  
[Web Privacy Policy](#) |  
[Nondiscrimination Statement](#)

## Related Links

[Cataract Surgery for Greenhorns](#)  
[EyeTransillumination](#)  
[Gonioscopy.org](#)  
[Iowa Glaucoma Curriculum](#)  
[Iowa Wet Lab](#)  
[Patient Information](#)  
[Stone Rounds](#)  
[The Best Hits Bookshelf](#)

## EyeRounds Social Media

Follow



[Receive notification of new cases,  
sign up here](#)  
[Contact Us](#)  
[Submit a Suggestion](#)